Interior of skull



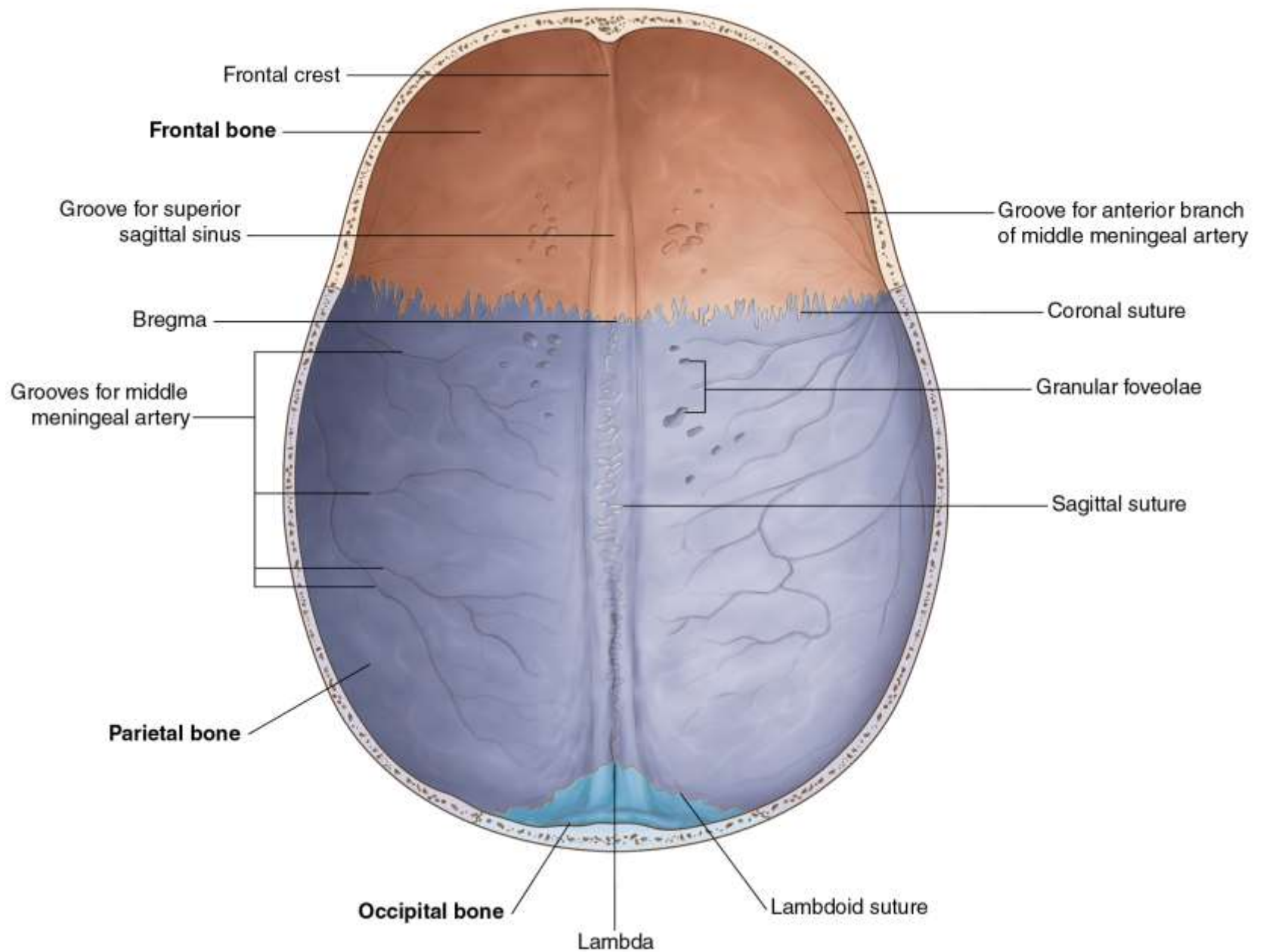

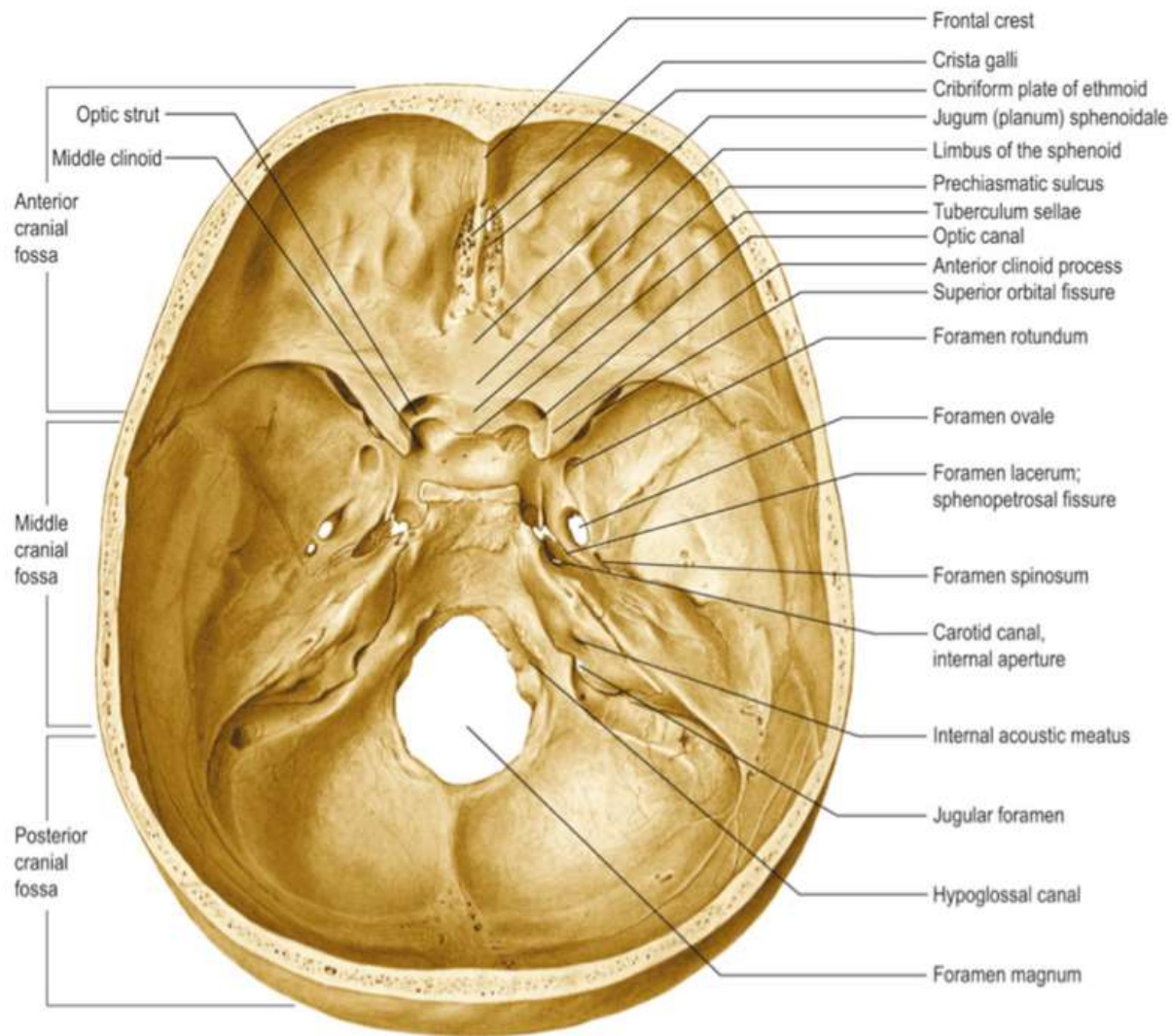

FIG. 34.7 The floor of the cranial cavity showing the cranial fossae.

Sobotta Atlas of Human Anatomy © Elsevier GmbH, Urban & Fischer, Munich.







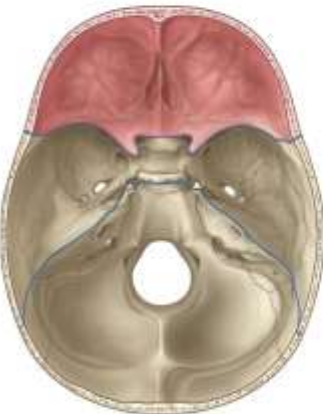

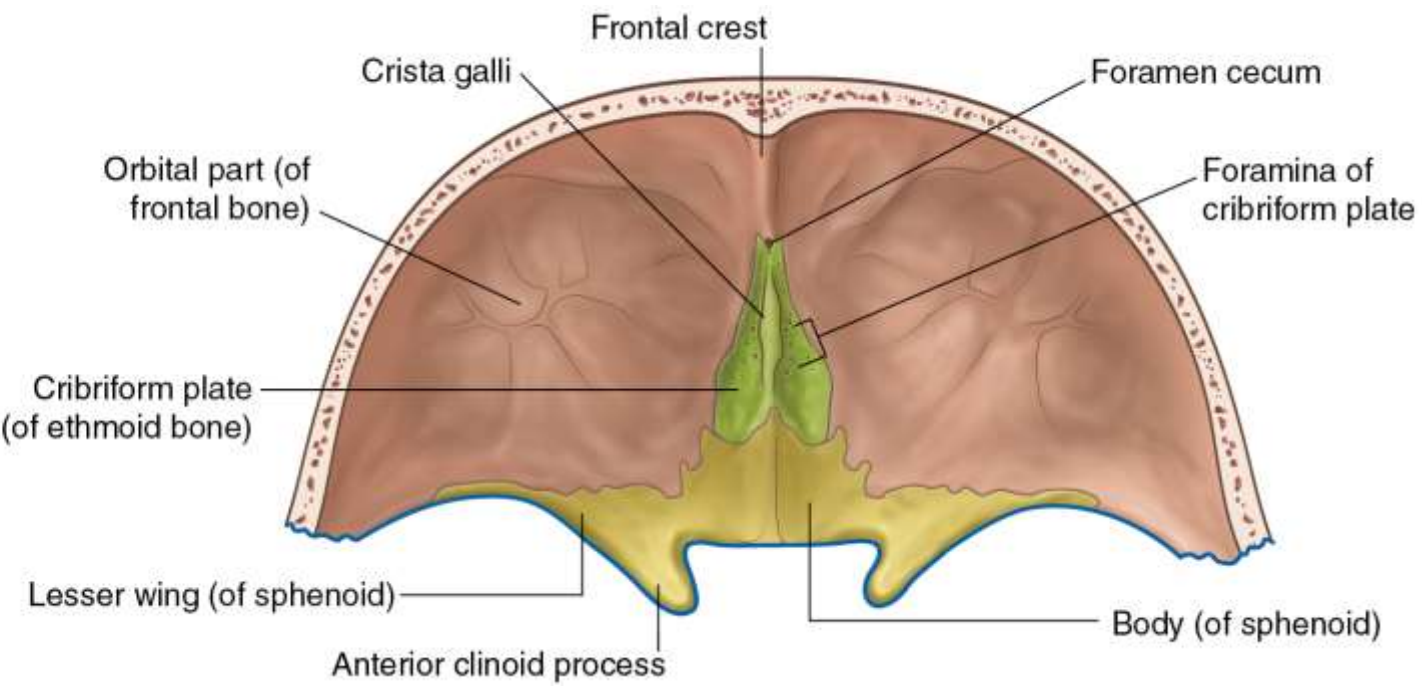

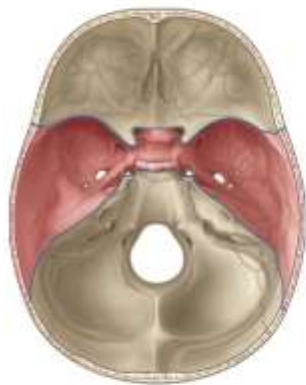

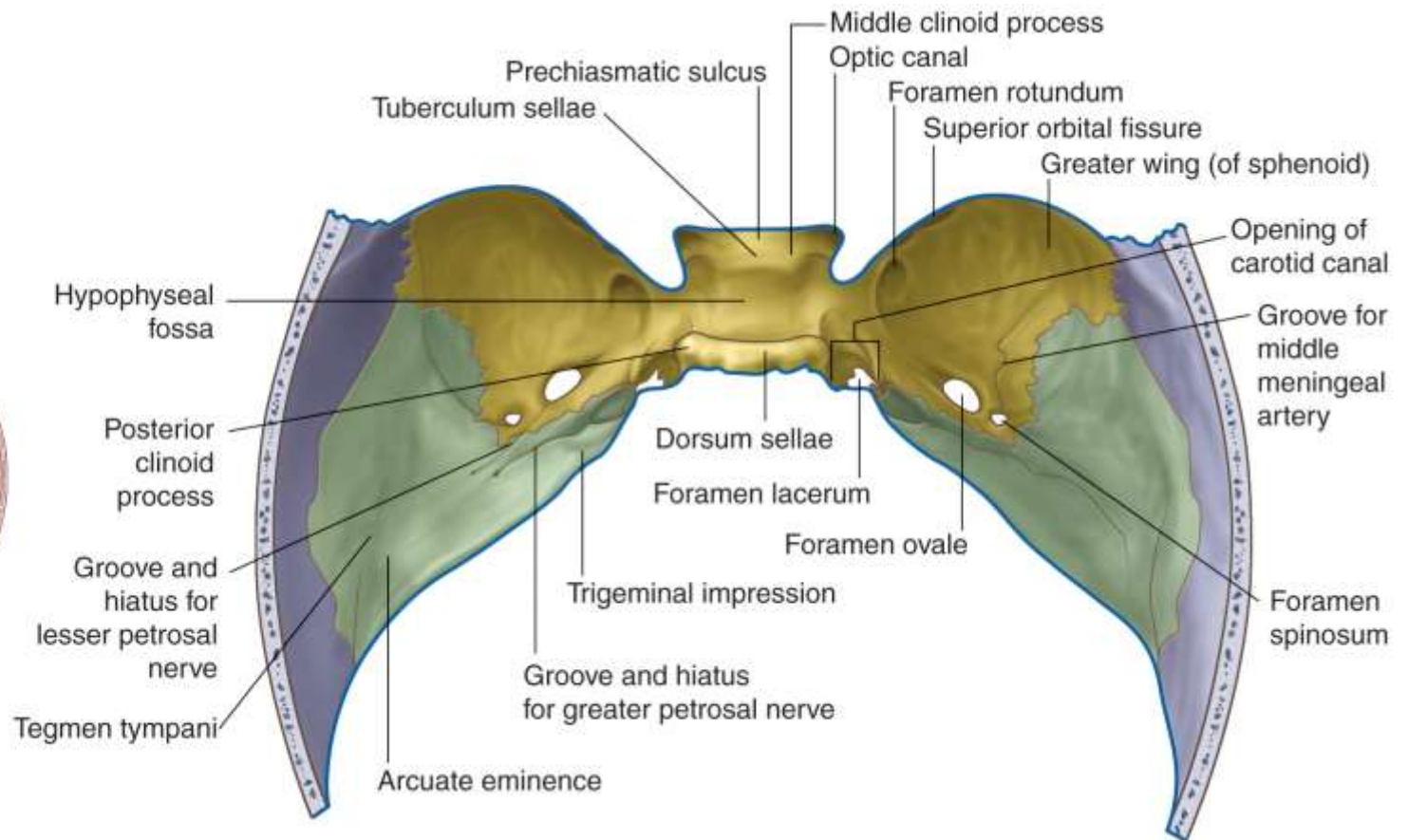

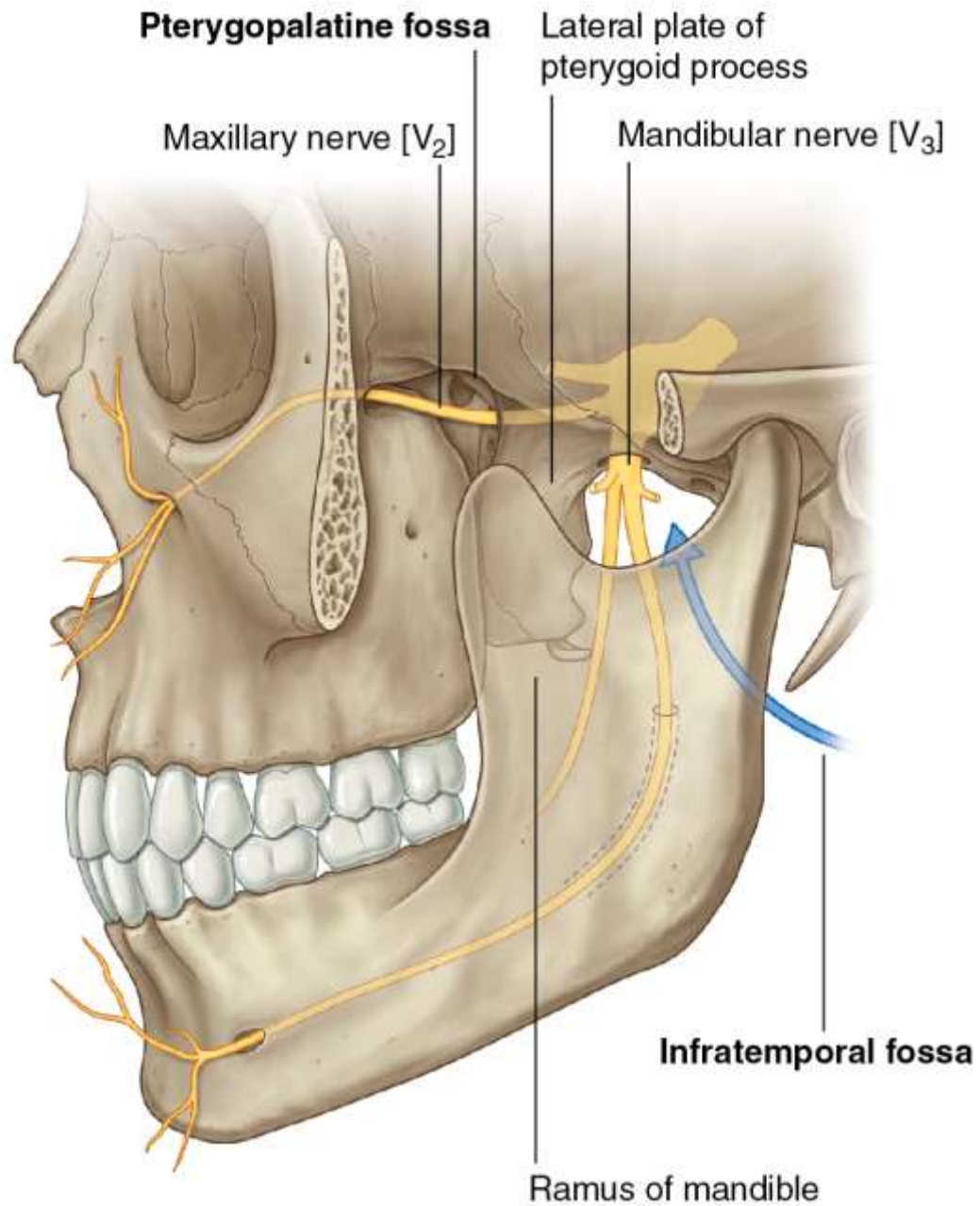

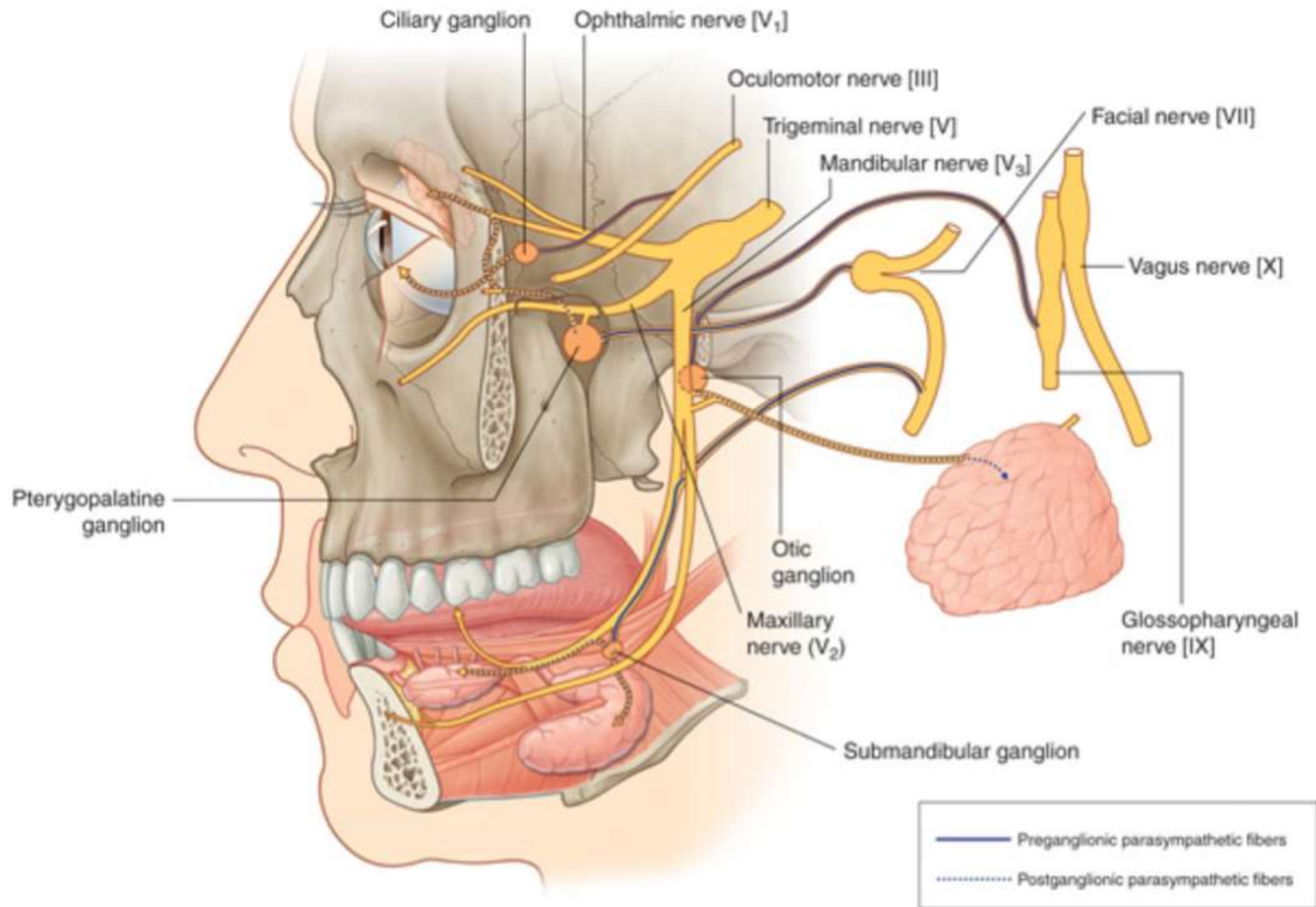

FIG. 8.14 Cranial nerves and parasympathetic innervation.

